### SPINAL STENOSIS Ethiopathogenesis, Diagnosis and Treatment

Robert Gunzburg M.D., Ph.D. Marek Szpalski, M.D.

#### DEFINITION

### • DURA/CAUDA EQUINA COMPRESSED IN A NARROW CANAL = "<u>CENTRAL</u>" STENOSIS

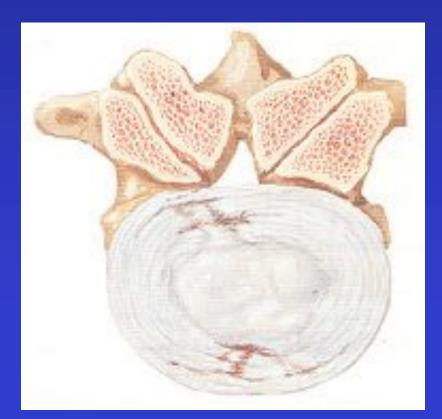

#### DEFINITION

### NERVE ROOT/DORSAL ROOT GANGLION OR SPINAL NERVE TRAPPED IN ITS PATHWAY = "<u>LATERAL</u>" STENOSIS

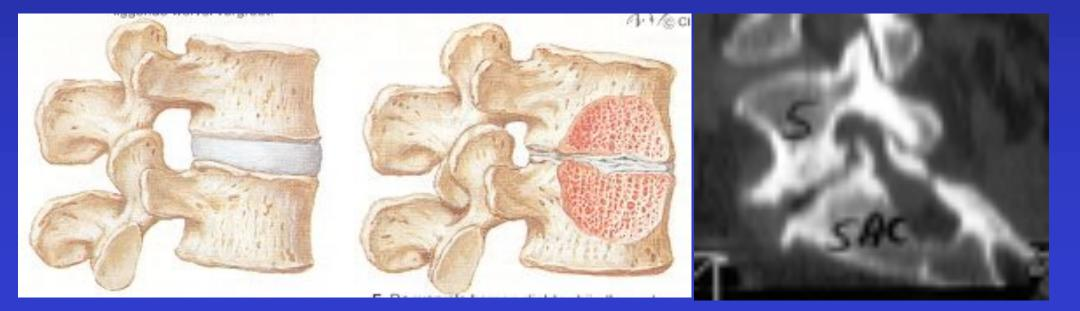

#### **ALWAYS A PATHOLOGY ?**

<u>UP T 21 % OF STENOSIS IN SYMPTOM-FREE INDIVIDUALS</u>

Boden et al , JBJS 1990 Jensen et al, NEJM 1994 Wiesel et al, Spine 1984

# STENOSIS = MORPHOLOGIC CONDITION

DOES NOT PER-SE IMPLY PATHOLOGY

 Congenital • Acquired (Facet Joint Hypertrophy / Degenerative Spondylolisthesis) • Mixed Iatrogenic / Traumatic

### Acquired

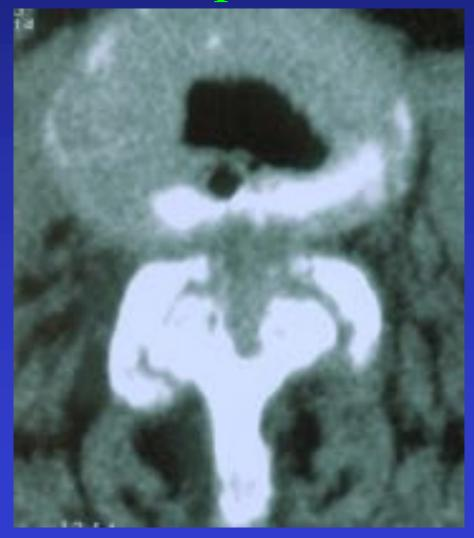

### Iatrogenic

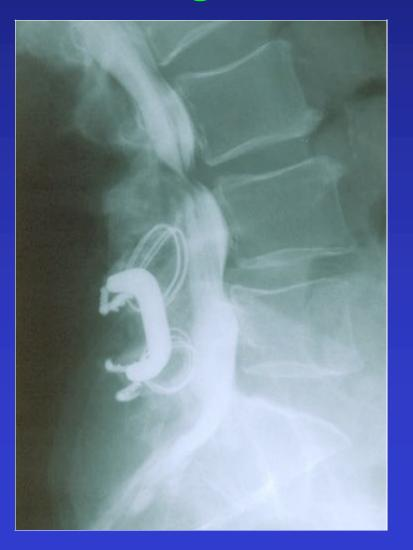

### **CLINICAL PRESENTATION**

- LOW BACK PAIN (LBP)
- NEUROLOGIC SIGNS AND SYMPTOMS
  - Neurogenic claudication
  - Radiculalgia
  - Cauda Equina Syndrom

### **Physical Signs**

None really pathognomonic

### CLINICAL PRESENTATION NEUROGENIC CLAUDICATION



"Onset of pain, tension and weakness upon walking in one or both legs, progressively increasing until walking becomes impossible and subsequent disappearance of symptoms after a period of rest"

Verbiest 1976

CLINICAL PRESENTATION NEUROGENIC CLAUDICATION

- Only during walking (not cycling)
- Sometimes pain without tension or weakness = "atypical leg pain"
- Restless legs (especially nocturnal)

CLINICAL PRESENTATION NEUROGENIC CLAUDICATION

### ΔΔ ARTERIAL CLAUDICATION

### Stenosis

### Arterial

- Must stop and stoop or sit
- Non smoker
- Palpation arteries
- Cycling goes well
- Downstairs more difficult
- Restless legs

- Must stop
- Smoker
- No arteries to palpate
- Can not cycle better
- Stairs irrelevant
- No restless legs

### CLINICAL PRESENTATION LOW BACK PAIN

- Chronic LBP
- Progressive worsening
- Positional LBP
  - Increases during trunk extension, standing, walking
  - Decreases during trunk flexion

### CLINICAL PRESENTATION RADICULALGIA

- Radicular pain more frequent than claudication
- Possible radiculopathy: weakness, paresthesia...
- Positive straight leg raising (Lasègue)
- Variable pattern: uni- or bilateral, poorly defined
- Positional:
  - Appears in upright position
  - Increases during trunk extension
  - Decreases during trunk flexion

CLINICAL PRESENTATION CAUDA EQUINA SYNDROME

- Intermittent or progressive
- Sensory-motor deficit
- Sphincter troubles
- Positional:
  - Related to upright position
  - Increases with walking

### DIAGNOSIS EMG

- The Sensitivity and Specificity of Electrodiagnostic Testing for the Clinical Syndrome of Lumbar Spinal Stenosis (Haig et al, Spine 2005)
- Electrodiagnostics has statistically significant, clinically meaningful specificity for spinal stenosis and detects neuromuscular diseases that may masquerade as stenosis.

### • yet

• MANY STENOSIS CASES = NORMAL EMG

### DIAGNOSIS PLAIN X-RAY

- Inter-pedicular distance
- Clothes-Peg Sign (Babin)
- Facet joint hypertrophy
- Disc space narrowing
- Oblique radiographs: neuroforamen Ø
  - Spondylolisthesis
  - Paget
  - ...etc

### **BABIN "CLOTHES-PEG" SIGN**

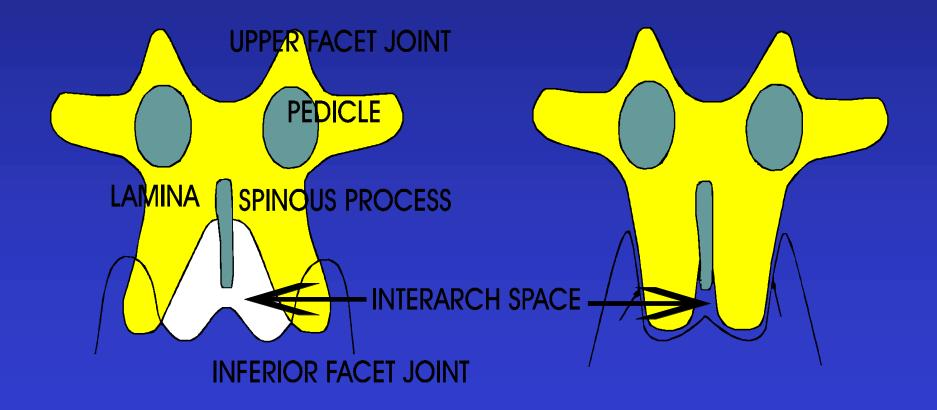



- Precise evaluation of morphology (constitutional and acquired factors)
- Enables precise and reproducible measures

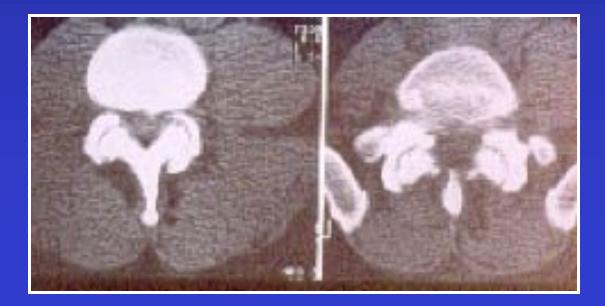

### DIAGNOSIS CT SCAN

- Enables good sagittal view with spiraled CT
- Enables Tri-D reconstruction
- BUT : <u>Supine position: underestimates stenosis</u> which increases in upright position (10-30 %)

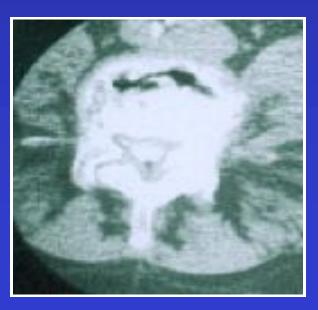

### DIAGNOSIS MRI

- Sagittal view enables to verify extension levels of stenosis
- Eliminates intra-dural pathologies
- BUT : <u>Supine position:</u> <u>underestimates stenosis which</u> <u>increases in upright position</u> (10-30 %)

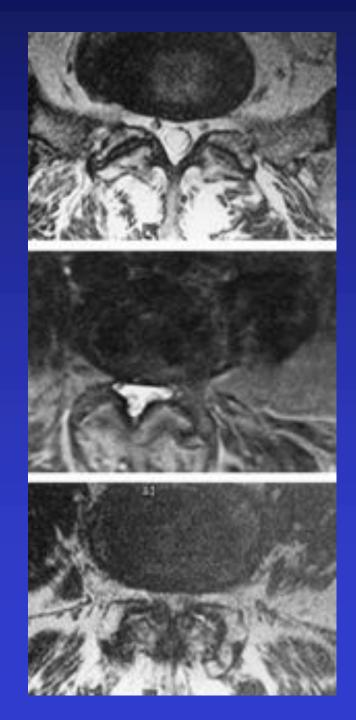

### DIAGNOSIS MYELOGRAPHY

 Good assessment of anterior discal participation to the stenosis

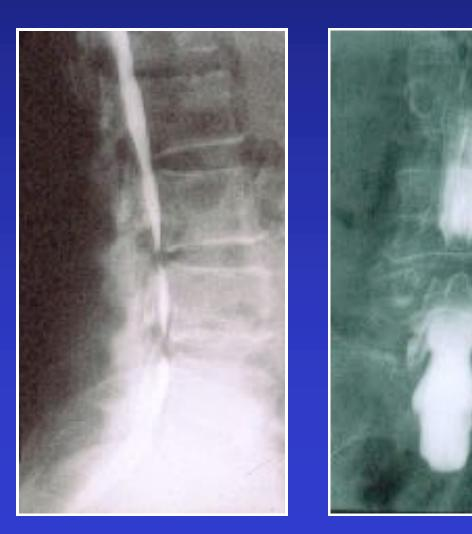

### DIAGNOSIS MYELOGRAPHY

- Only test which enables investigation in loading postures and dynamic (flex-ext) views. (Nakstad et al 1983, Schumacher 1986,Wilmink & Penning 1983)
- Evaluates 'instability'

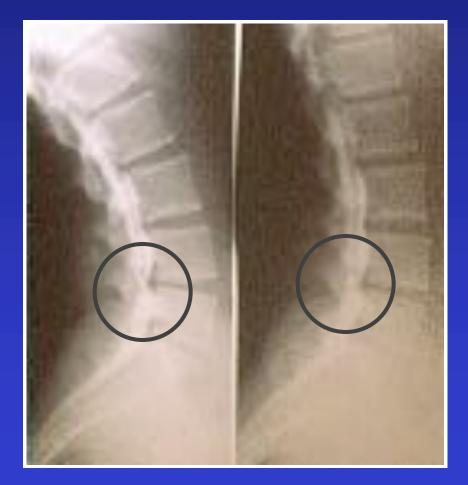

### DIAGNOSIS MYELOGRAPHY

#### • Can be completed by myelo-scan

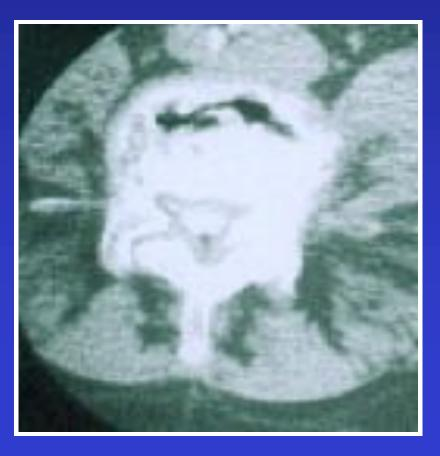

ORIGIN OF SYMPTOMS RADICULALGIA

- Direct entrapment (lateral recess, foramen...)
- Increased compression by protruding disc and liamentum flavum during upright position

ORIGIN OF SYMPTOMS LOW BACK PAIN

- Disc Degeneration
- Instability (?)
- Increased pressure on intracorporeal veins (Arnoldi 1976, Rothman & Simeone 1992)
- Muscle tension
- $\mathbf{O}$

ORIGIN OF SYMPTOMS NEUROGENIC CLAUDICATION



- Abnormal nerve function: accumulation of metabolites and inadequate oxygenation: borderline function worsened by effort.
- Central stenosis at one level does not give neurogenic claudication nor does isolated lateral stenosis (Porter 1996)

ORIGIN OF SYMPTOMS NEUROGENIC CLAUDICATION

- Two-level compression below arterial pressure
  - Root veins vulnerable to congestion in uncompressed segment : veinous pooling
  - 2 C : bilateral claudication
  - 1 C 2L: bilateral claudication
  - 1 C 1L: unilateral cmaudication

### VEINOUS POOLING 2 LEVEL CENTRAL STENOSIS

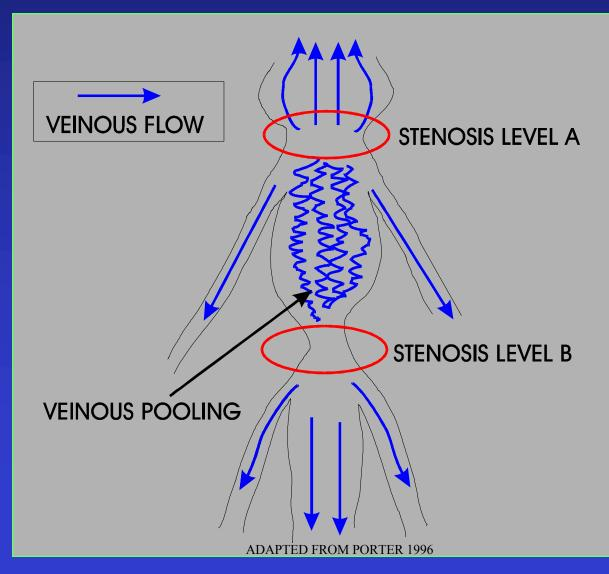

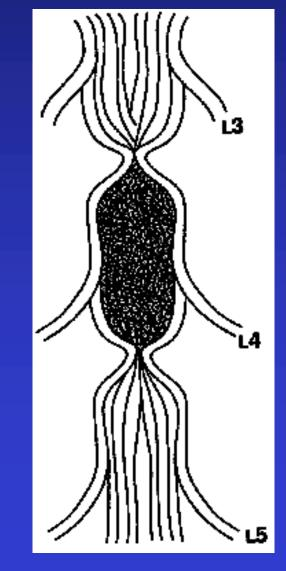

### VEINOUS POOLING CENTRAL + LATERAL STENOSIS

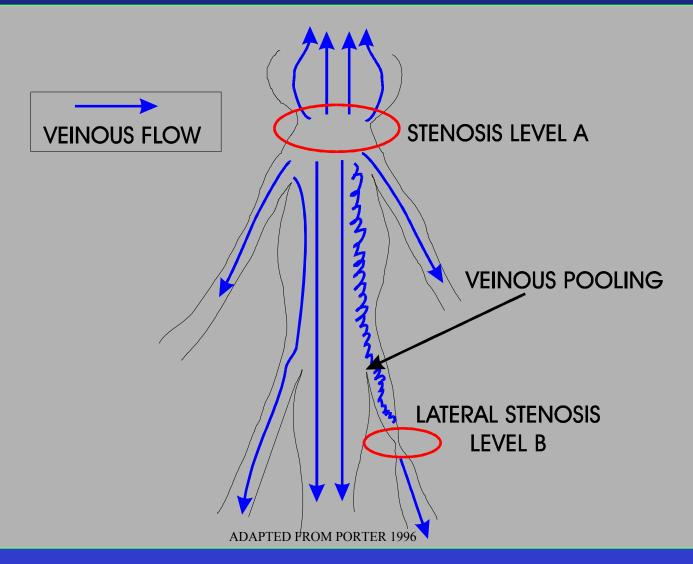

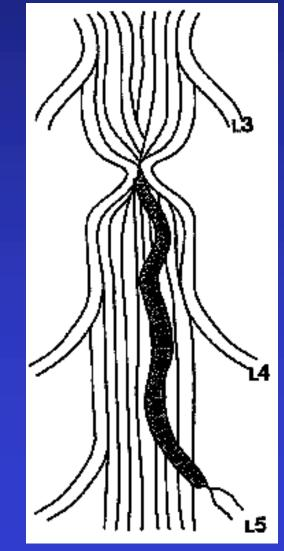

ORIGIN OF SYMPTOMS NEUROGENIC CLAUDICATION RELATION WITH WALKING ?

- Normally arterial vasodilation accompanies exercise. Venous pooling may interfere with this mechanism causing failure of motor activity in the legs
- Arteriosclerosis (common in spinal stenosis age group) can cause a failed arterial response of cauda equina vessels

ORIGIN OF SYMPTOMS NEUROGENIC CLAUDICATION

#### **RELATION WITH WALKING ?**

- Segmental rotation during walking reduces root canal space : specific to walking
- Impaired circulation of cerebro-spinal fluid may increase root vulnerability to venous congestion (Porter theory)

ORIGIN OF SYMPTOMS NEUROGENIC CLAUDICATION

• Walking = upright posture = narrower canal

• Cycling = flexed posture = wider canal

## Treatment

### **CONSERVATIVE TREAMENT**

### NSAI Rest, Analgesics, Muscle relaxants Physiotherapy De-lordosing Choropractic

### **EPIDURAL STEROIDS**

Rationale: anti-inflammatory action of steroids (Benzon 1986)

## EPIDURAL STEROIDS

Cost Utility Analysis of Lumbar Interlaminar Epidural Injections in the Treatment of Lumbar Disc Herniation, Central Spinal Stenosis, and Axial or Discogenic Low Back Pain

Manchikanti et al, Pain Physician 2017

Lumbar interlaminar epidural injections in patients nonresponsive to conservative management in the treatment of spinal stenosis in the lumbar spine shows the clinical effectiveness and cost utility of these injections of \$1,976.58 for direct costs with a total cost of \$3,301 per QALY

## **EPIDURAL STEROIDS**

Transforaminal epidural steroid injection in lumbar spinal stenosis: an observational study with two-year follow-up

Davis et al, Br J Neurosurg 2017

Considerably lower percentage patients opt for surgery than previously demonstrated by the available literature

Trans Foraminal Epidural Injection (FESI) is a reasonable treatment for lumbar spinal stenosis and can result in long-term relief from symptoms in a high proportion of patients

## SURGERY

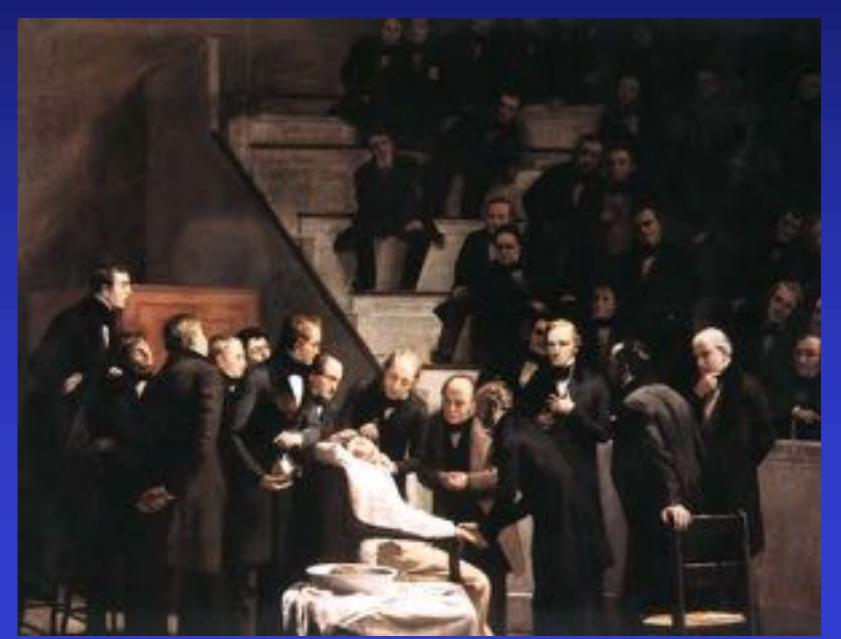

## SURGICAL TREATMENT

<u>Agressive bony resection</u> to "unroof" the subarticular and foraminal zones leads to insufficiency of facet joints and pars with subsequent <u>iatrogenic instability</u>

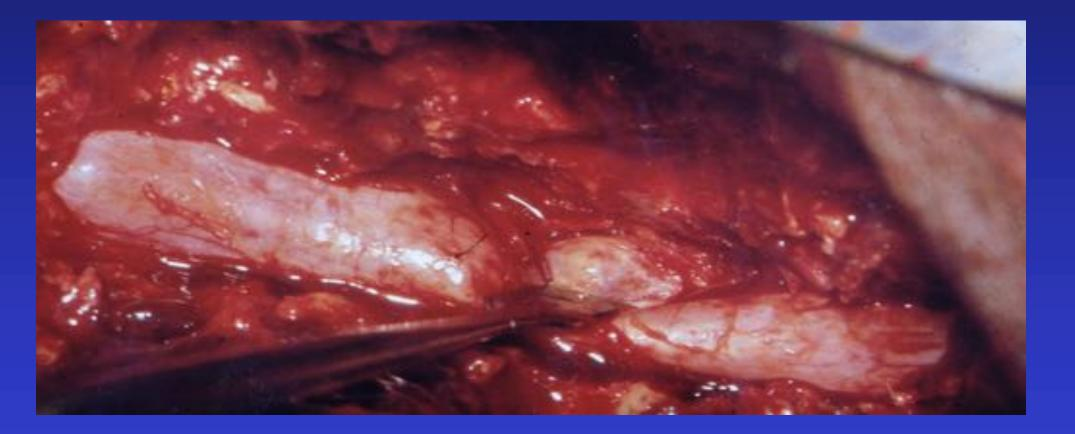

## SURGICAL TREATMENT

#### Laminectomy/Flavectomy/Arthrectomy

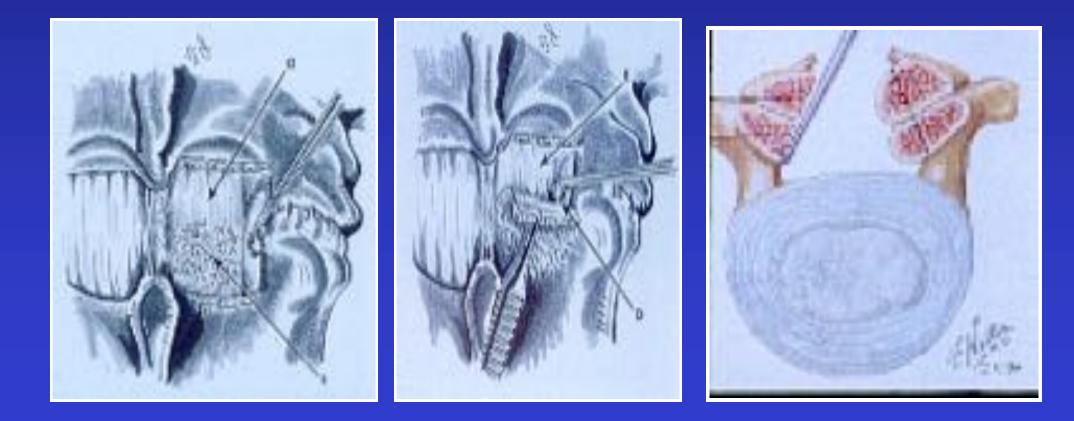

multifidus is freed bilaterally from spinous process and lamina and retracted widely

supra- and interspinous ligaments are resected with inferior and superior halves of respective spinous proceses

## paraspinal muscle denervation and atrophy

loss of supra-/interspinous ligament complex leads to instability

dead space potential for haematoma and scar formation

loss of median posterior furrow may be of cosmetic concern

## SURGICAL TREATMENT

- 'Recalibration' (Senegas '88)
- 'Laminarthrectomy': sublaminar central canal decompression combined with bilateral foraminal and nerve root canal decompression with preservation of the midline structures (*Crock*)
- Endoscopic laser foraminoplasty

# FRASER technique adapted from



Yong Hing and (1986) Kirkaldi-Willis (1978), Crock (1985) and Cornish

## LAMINOTOMY with PARTIAL ARTHRECTOMY

## LAMINARTHRECTOMY

\_\_\_\_

Standard prone position

Midline incision down to dorsolumbar fascia

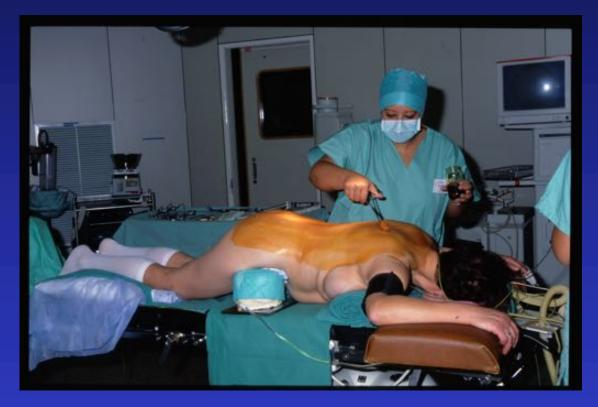

Incision of dorsolumbar fascia 5 mm off the midline to preserve supraspinous ligaments

Multifidus freed from spinous process and lamina, up to medial aspect of facet joint

# Osteotomy spinous processes just superficially to junction with lamina

Weiner BK, Fraser RD, Peterson M. Spinous process osteotomies to facilitate lumbar decompressive surgery.

Spine 1999;24:62-66

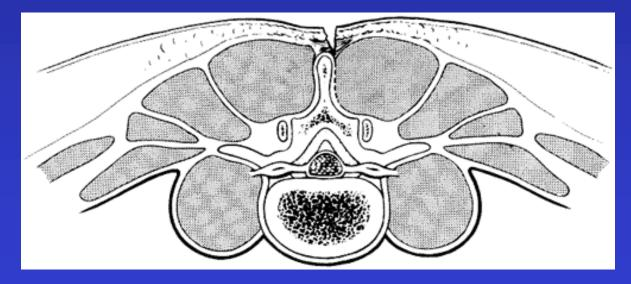

Self-retaining retractor (Keon-Cohen) through interspinous notch on the contralateral side and multifidus ipsilaterally

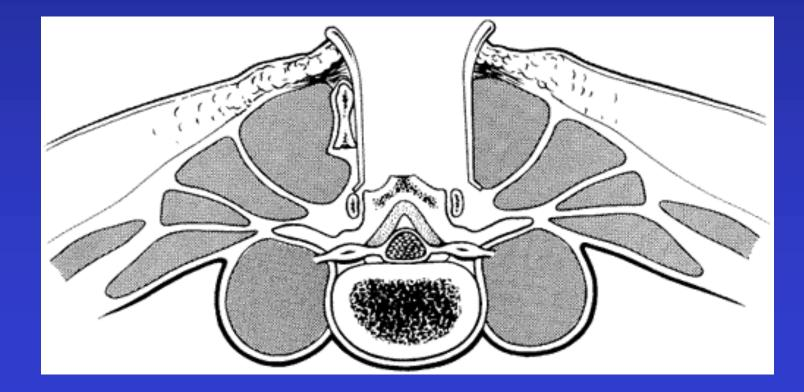

#### Flavectomy

Partial laminectomy (1/2 superior, 1/4 inferior lamina)

Decompression of subarticular and foraminal zones in an undercutting and trumpeted fashion

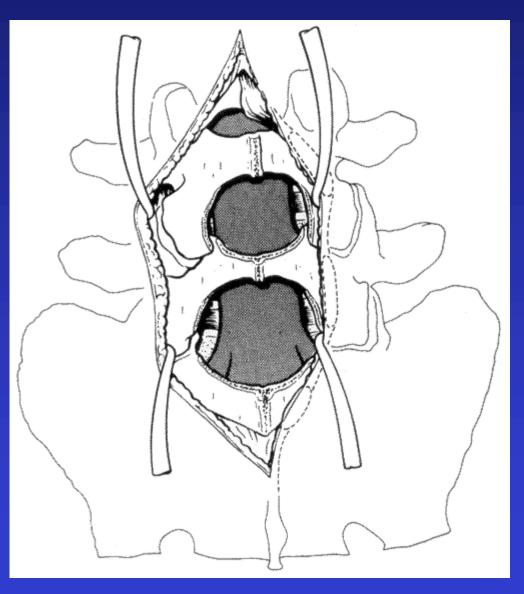

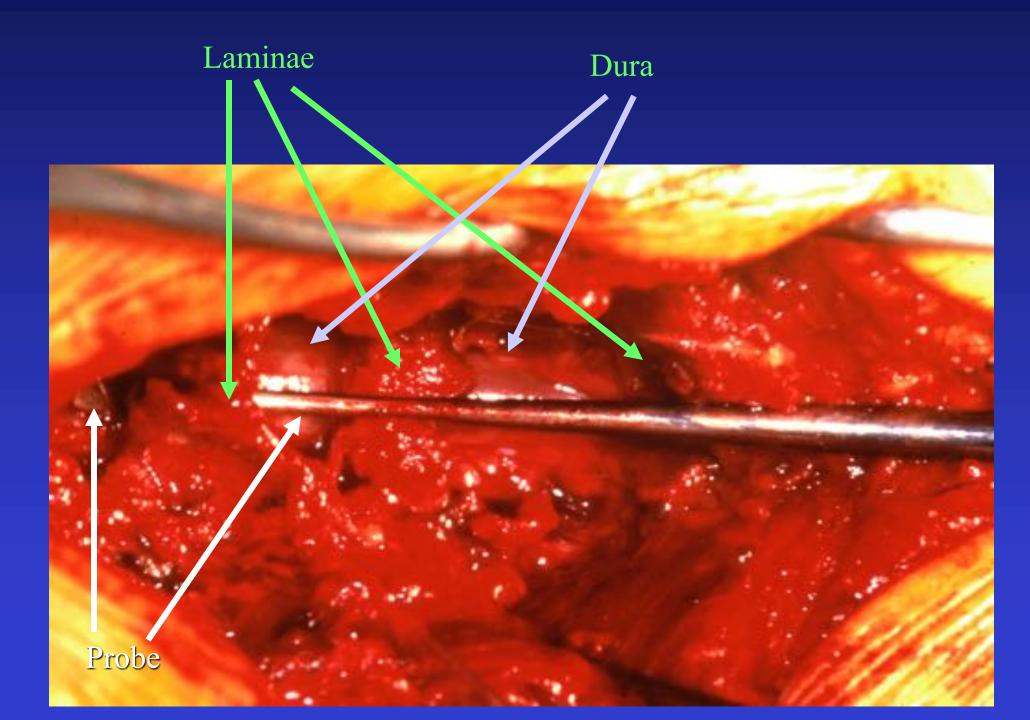



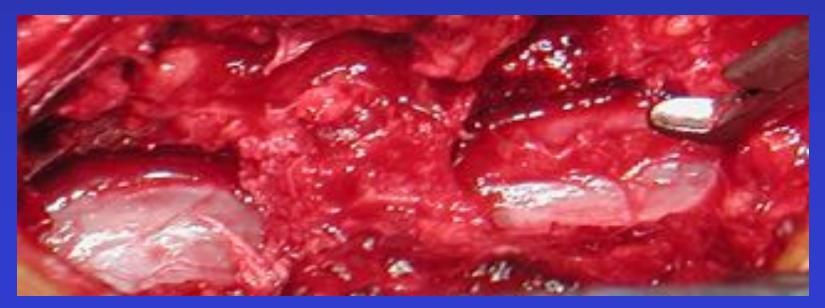

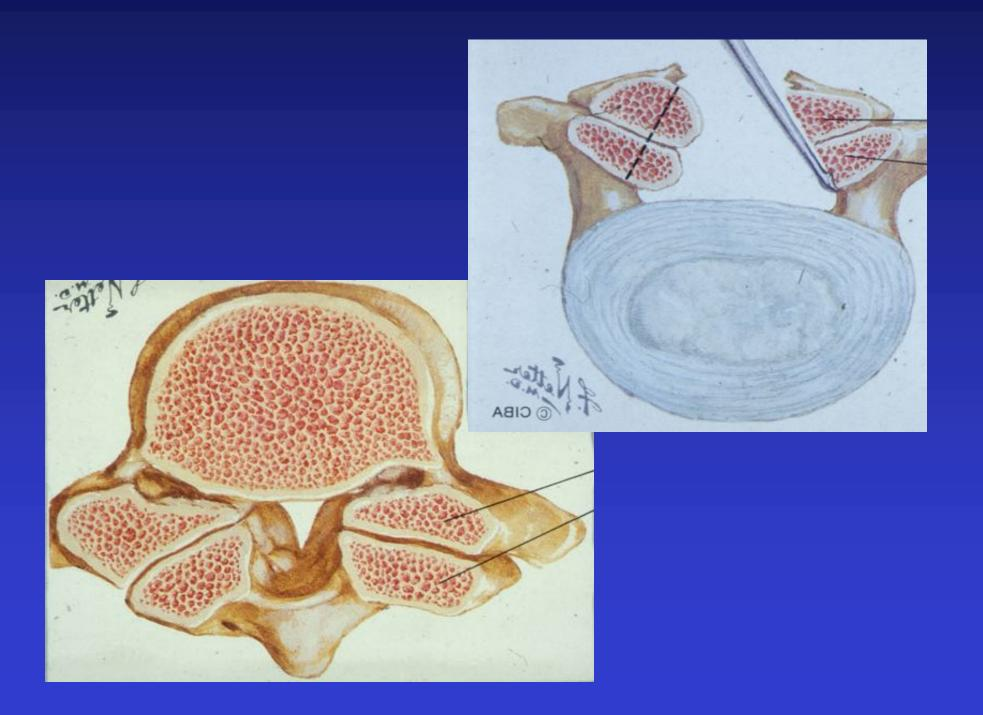

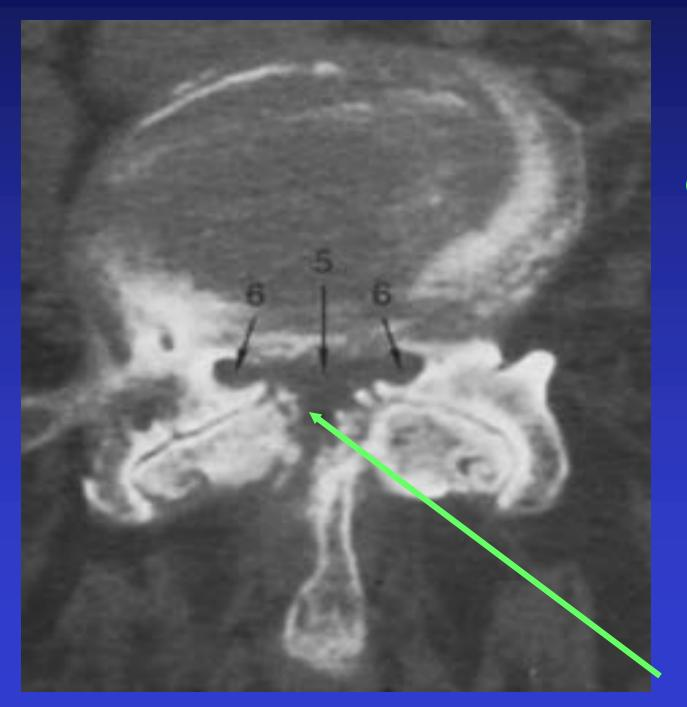

Adequate decompression also of lateral recess

Kerrison Rongeur

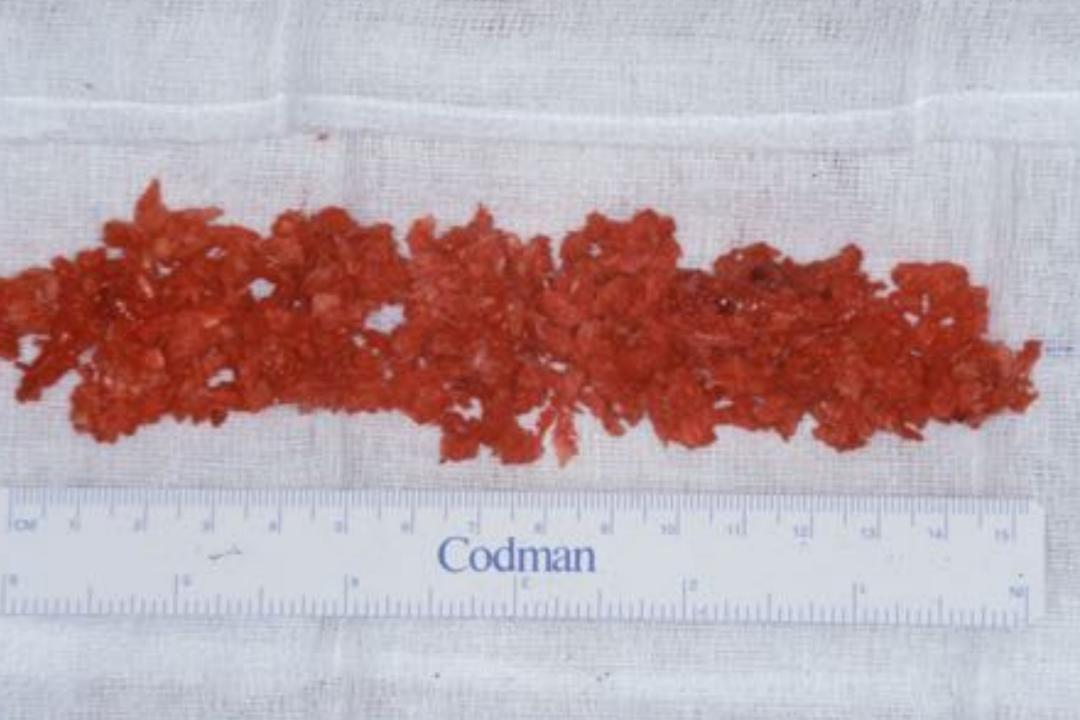

#### Removal of retraction

Resuturing dorsolumbar fascia to supraspinous ligament with osteotomized spinous processes resuming their native positions

#### **RESTITUTIO AD INTEGRUM**

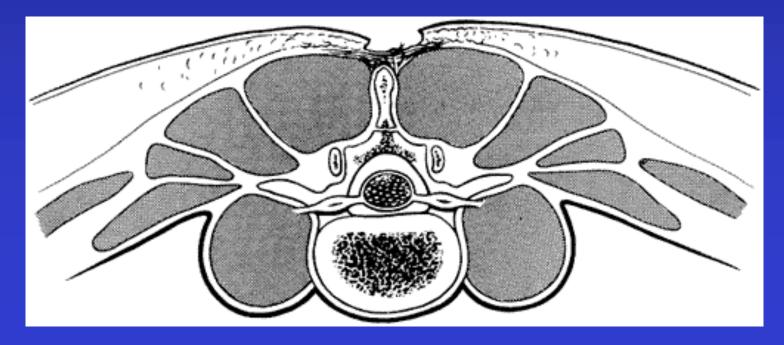

- Average blood loss 250 ml
- Only one suction drain
- Resumption of walking: day 1 post-op
- Resumption of work: 6-12 weeks

- Blunt disector
- Kerrison rongeurs of different lenghts, widths and angulations
- (Power drill)
- Retraction with plastic suction tip



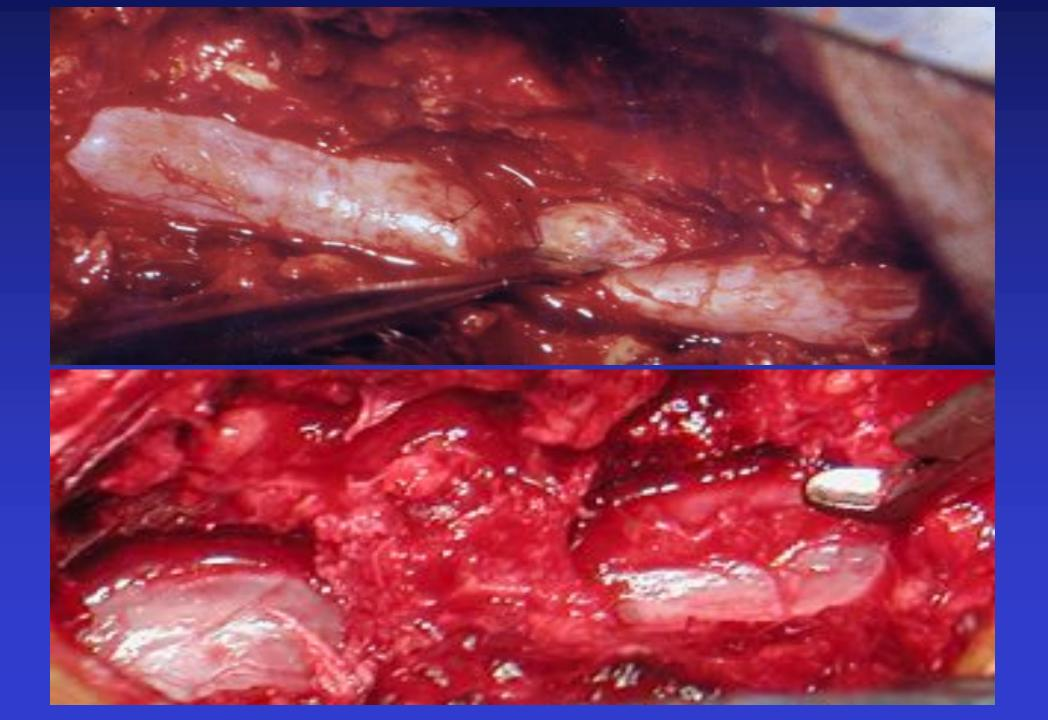

Clinical and Psychofunctional Measures of Conservative Decompression Surgery for Lumbar Spinal Stenosis: A Prospective Cohort Study

R. Gunzburg<sup>,</sup> T.S. Keller, M. Szpalski, K. Vandeputte, K.F Spratt

- January '96 & January '98
- 36 consecutive patients
- Clinically & Radiologically spinal stenosis
- Failed conservative Tx/ min 1 year
- No previous spinal surgery
- No added fusion
- No spondylolisthesis
- Single surgeon (R.G.)

## Pre-Surgery: clinical features

• Clinical examination by Independant Orthopaedic

surgeon observer (K.V.)

• NOS non-organic physical signs (Waddell)

#### Pre-Surgery: outcome assessments

- Disability index (WDI) <u>Waddell</u>
- Oswestry Low Back Disability Questionnaire (ODI)
   <u>Fairbank</u>
- Low Back Outcome Score (LBOS) Greenough
- General questionnaire

## Pre-Surgery: trunk dynamometer testing

- Isostation B200
- Dynamic flexion-extension
  velocity was measured at 25%
  & 50% of maximum torque in sagittal plane



## Pre-Surgery: CT-scan imaging

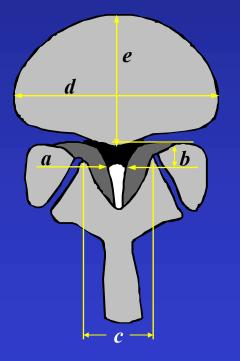

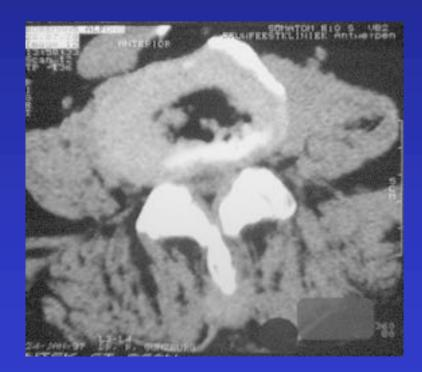

## Follow-up

- Identical clinical evaluation by an independant orthopaedic surgeon observer
- Isostation B200 Trunk Function Analysis
- Self-administered questionnaires
- CT-scan (operated level only)

### Questions at Follow-up

- Were you happy with the care you received during your hospital stay?
- Were you happy with the operation itself?
- Would you have the same operation again?

## Defining successful outcome: 4 variables

- VAS
- Self reported functional status (LBOS)
- Reduction of pain while walking
- Reduction of leg pain

## At least 3 out of 4 improved

#### Statistical Analysis Treatment Efficacy

Patient age, gender and variables such as the number of operative levels were considered in conjunction with changes in health status following surgery.

Treatment efficacy was evaluated within a three variable crossed factorial design considering *number of operative levels*, and *changes in outcomes* from pre- to post-operative assessment using mixed model analysis of variance (ANOVA) techniques.

- 17 males, 19 females
- mean age at surgery: 60 years
- 18/36 had aortic calcifications
- 10 smokers
- average follow-up 1.7 years

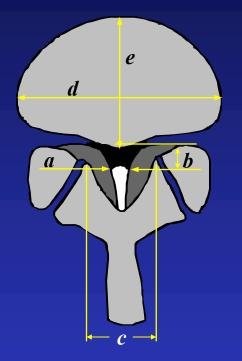

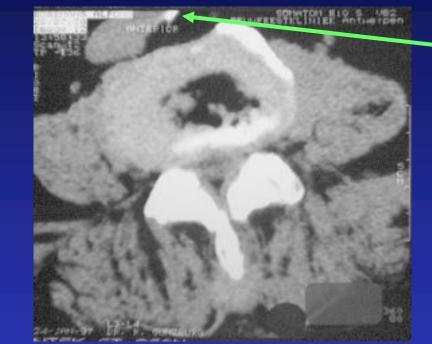

#### **Aortic calcification**

#### Pre-op

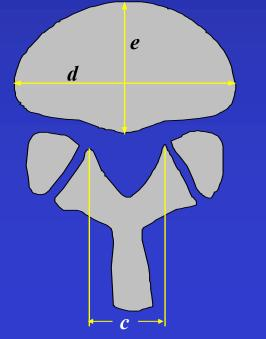

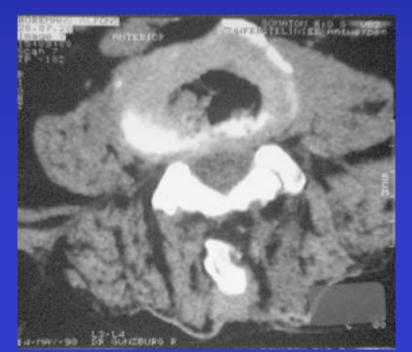

#### Post-op

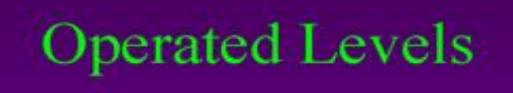

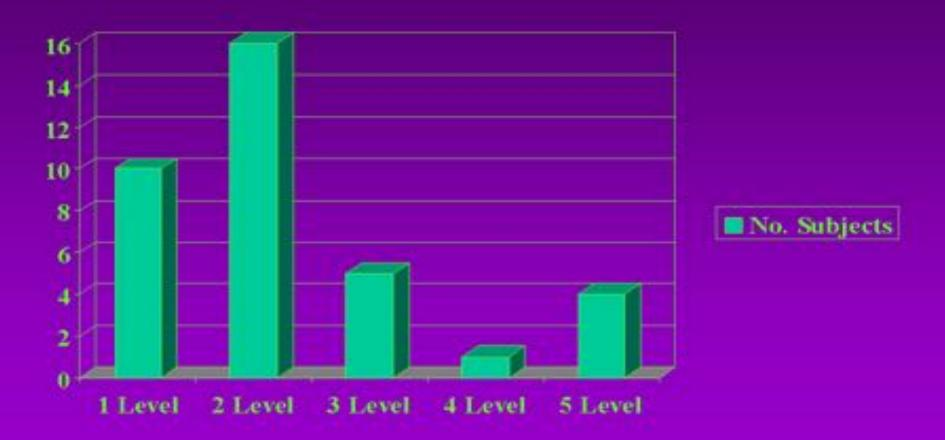

- Average duration of operation =  $68 \pm 33$  min
- Length of hospital stay averaged =  $6.0 \pm 4.9$  days

 $\Rightarrow$  There were no significant differences in hospital stay relative to number of operative levels or gender.

- 34 patients responded to satisfaction questionnaire
- 94% were happy with the *care* administered during hospital stay
- 97% reported satisfaction with the *operation itself*
- 65% indicated they would undergo the same operation again

- No statistically significant differences for subgroups based on gender, operative age or number of operative levels
- However, of the patients who had a *one level decompression*, 89% would have the operation again compared to 37% of patients who had *multilevel decompressions*

Four self-reported outcomes were considered to evaluate improvement after surgery

All demonstrated statistically significant pre- to post-operative changes consistent with improved health status

VAS ( $66 \pm 21$  pre to  $36 \pm 31$  post, p < 0.004) ODI ( $42 \pm 14$  pre to  $31 \pm 19$  post, p < 0.0031) WDI ( $6.0 \pm 1.9$  pre to  $3.6 \pm 2.3$  post, p < 0.0034) LBOS ( $28 \pm 10$  pre to  $40 \pm 17$  post, p < 0.005)

### **Predicting successful Outcome**

14/36 improvement on all four criteria7/36 improvement on three/four

Therefore 21/36 (**58.3%**) successful outcomes 12/36 improvement on two/four 3/36 improvement in one/four

• VAS

• Self reported functional status (LBOS)

- Reduction of pain while walking
- Reduction of leg pain

## Conclusion

Conservative surgical decompression

- maintains spinal stability
- minimizes tissue disruption
- no violation of the laminae, facet joints and interspinous ligaments

# Conclusion

General function and disability questionnaires instruments designed for and commonly used in low back pain can be used to assess outcome of surgical treatment of spinal stenosis

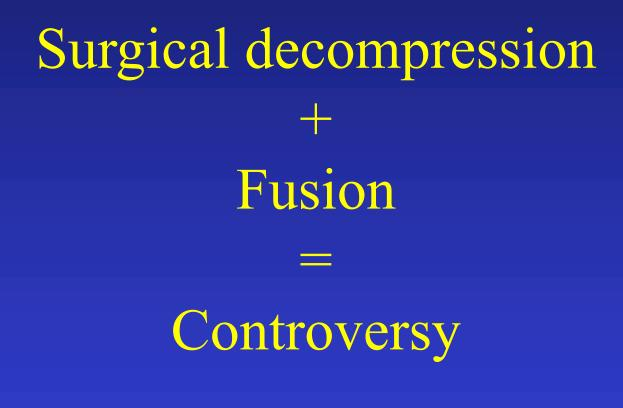

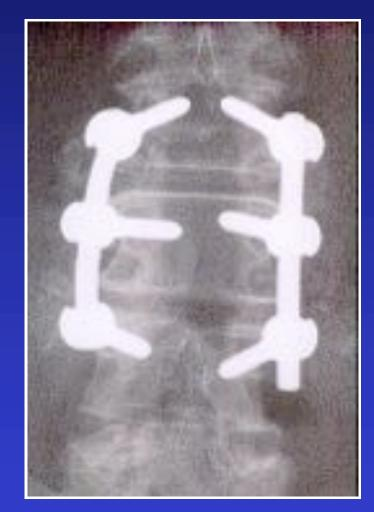

Comparison of surgical procedures for degenerative lumbar spinal stenosis: a meta-analysis of the literature from 1975 to 1995 Niggemeyer et al., Eur Spine J 1997

 We found that in patients suffering degenerative spinal stenosis for up to 8 years, decompression without fusion showed the best results Effectiveness of surgery for lumbar spinal stenosis: a systematic review and meta-analysis Machado et al., PLoS One 2015

- MEDLINE, EMBASE, AMED, CINAHL, Web of Science, LILACS and Cochrane Library
- Decompression plus fusion is not more effective than decompression alone

Fusion or Not for Degenerative Lumbar Spinal Stenosis: A Meta-Analysis and Systematic Review Shen et al, Pain Physician 2018

- 5 electronic databases (PubMed, EMBASE, MEDLINE, Cochrane Library, and CENTRAL)
- Only randomized controlled trials (RCTs) assessing the comparison between decompression and fusion surgery for DLSS were included.
- Additional fusion surgery seems unlikely to result in better outcomes for patients with DLSS
- But it may increase additional risks and costs

